UC Davis

Dermatology Online Journal

Title

A rare pigmentary disorder in two non-identical siblings: Griscelli Syndrome -type 3

Permalink

https://escholarship.org/uc/item/4r42t43w

Journal

Dermatology Online Journal, 20(7)

Authors

Kaur, Sarabjit Jindal, Nidhi Dayal, Surabhi et al.

Publication Date

2014

DOI

10.5070/D3207023127

Copyright Information

Copyright 2014 by the author(s). This work is made available under the terms of a Creative Commons Attribution-NonCommercial-NoDerivatives License, available at https://creativecommons.org/licenses/by-nc-nd/4.0/

Peer reviewed

Volume 20 Number 7 July 2014

Case Presentation

A rare pigmentary disorder in two non-identical siblings: Griscelli Syndrome –type 3

Sarabjit Kaur, Nidhi Jindal, Surabhi Dayal, Vijay Kumar Jain, Vijayeeta Jairath, Sunny Virdi

Dermatology Online Journal 20 (7): 7

Pt. B.D.Sharma, PGIMS, Rohtak, Haryana, India. Correspondence:

Sarabjit Kaur Senior Resident Department of Dermatology Pt BDS PGIMS, Rohtak, Haryana, India drsarabjit14@yahoo.com

Absract

Griscelli Syndrome (GS) is a rare autosomal recessive disorder characterized by pigmentary dilution of the hair and skin (partial albinism). Three different types (1-3) caused by mutation in three different genes have been described. Patients with GS type 1 have primary central nervous system dysfunction; type 2 patients commonly develop hemophagocytic lymphohistiocytosis and type 3 patients present with partial albinism only. Two siblings discussed here had silvery hair, eyebrows and eyelashes since birth with no features suggestive of immunodeficiency or neurological impairment, making it an even rarer presentation of Griscelli Syndrome, type 3. Diagnosis was confirmed on light microscopy (LM) of hair shafts. Both GS1 and GS2 have been described earlier. However, extensive search of the literature failed to reveal a similar presentation from Indian origin. This is the first ever report of GS-3 in non-identical siblings from India.

Introduction

GS is a rare autosomal recessive disorder with characteristic pigmentary dilution of the skin and hair. Light microscopy of hair and skin shows the presence of large clumps of pigment in hair shafts and an accumulation of melanosomes in melanocytes [1]. Three different subtypes are caused by mutations in the Myosin Va (MyoVa) (GS1, Elejalde), small GTPase protein RAB27A (GS2), or melanophil MLPH (GS3) genes, respectively. The protein complex formed by these is essential for the capture and movement of melanosomes in the actin-rich cell periphery of melanocytes [2].

Case synopsis

Two non identical siblings (elder male child, eight years of age and younger female child, two years of age) were referred from the department of pediatrics for the evaluation of silvery grey hair. Mother revealed that two out of three siblings were affected. Children were born from a first-degree consanguineous marriage. Both the children had silver grey (leaden) scalp hairs, eyebrows, and eyelashes since birth (Figure1, Figure2). Family history was insignificant. Examination of both children revealed normal vitals; height and weight of elder child was 118cm and 18 kg and younger child was 78cm and 10 kg. Nutritional and developmental status was normal for their age. There was no history of any change in skin color, fever, irritable behavior, pain in the abdomen, jaundice, photosensitivity, mental retardation, seizures, headache, bleeding tendency, or repeated skin infections. Systemic examination was normal. All baseline investigations were within normal limit. Coagulation and lipid profile was within normal limit. Viral markers for hepatitis were negative. Chest roentgenogram and ultrasound abdomen of both patients had no abnormality. Magnetic resonance imaging of the brain was completely normal. Microscopic examination of hair shafts of both the patients showed large discrete clumps of melanin pigment along the length of the shaft (Figure3, Figure4). Clinical features, pigment clumping in the hair shaft, normal laboratory investigations, and absence of neutrophilic inclusions on blood smear differentiated the present case (Griscelli Syndrome type-3) from GS type-1 and GS type-2 and further excluded Chiediak Higashi Syndrome (CHS) and Eljalde syndrome (ES). Mother was counseled about the course and prognosis of the disease and was reassured.

Both patients receive yearly follow up and have not yet developed any features suggestive of neurological or immunological impairment.

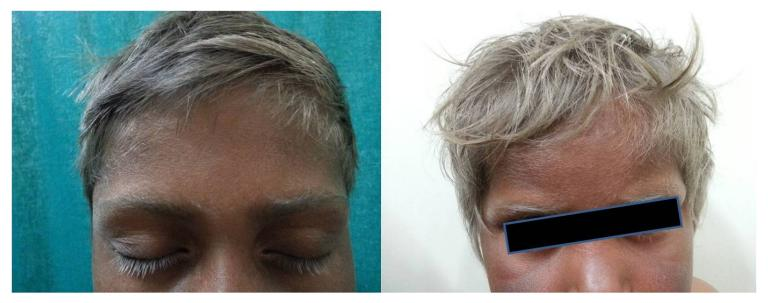

Figure 1. Eight year old male child with silver grey scalp hairs, eyebrows, and eyelashes since birth.

Figure 2. Two year old female child with silver grey scalp hairs, eyebrows, and eyelashes since birth.

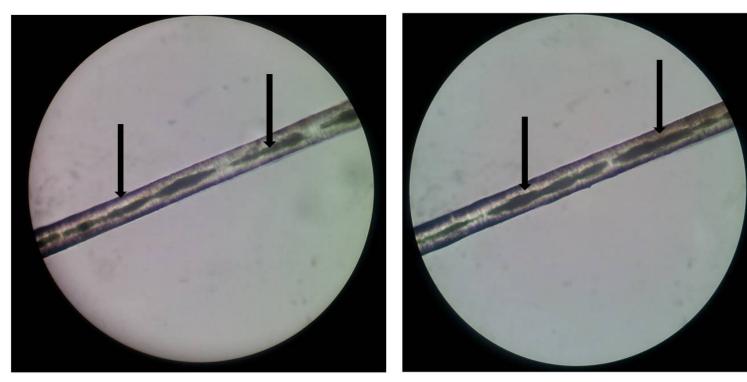

Figure 3. LM- Large clumps of melanin distributed irregularly along the length of hair shaft of eight year old male child.

Figure 4. LM- Large clumps of melanin distributed irregularly along the length of hair shaft of two year old female child

Discussion

Claude Griscelli and Michel Prunieras in 1978 described Griscelli Syndrome in two girls with partial albinism and immunodeficiency [3]. It was differentiated from Chediak-Higashi Syndrome on the basis of differences in light and electron microscopic examination of skin and hair. Since then, a little over than 60 cases of GS have been reported in the medical literature, mostly from the Turkish and Mediterranean populations [4]. A few cases have been reported from different regions of India. Literature revealed three case reports from South India [5,6,7], two from Mumbai [8,9], and one case from New Delhi [10].

The common pigmentary defect observed in the three types (GS1, GS2 and GS3) results from a defect in the interaction of three encoded proteins for melanosome transport [1]. Most patients are diagnosed between 4 months and 7 years of age [4]. GS1 has characteristic albinism with severe neurological impairment. The second type (GS2) is associated with albinism and a primary immunodeficiency owing to an impairment of T cell and natural killer cytotoxic activity, which culminates in a life-threatening condition known as hemophagocytic syndrome or hemophagocytic lymphohistiocytosis (HLH).

The third type of GS, caused by a mutation in the melanophilin gene (MLPH), is restricted only to hypopigmentation defects [11]. The main differential diagnoses in our patient were the Griscelli Syndrome type 1, 2 and 3, Chediak-Higashi Syndrome, and Elejalde Syndrome (Discussed in detailed in Table 1[1,11,12]). A retrospective study by VV smith et al [13] of 322 hair samples suggested that light microscopic examination of scalp hair is an inexpensive, rapid, non-invasive, and first line investigation, which can provide valuable diagnostic information in silvery hair syndromes. It is important to examine as many strands of hair as possible because every hair may not demonstrate morphological abnormalities in the lengths examined. The various other investigations to diagnose GS are electron microscopy of hair shaft and skin, polarized microscopy (shaft looks bright with a monotonously whitish appearance), skin biopsy, and genetic study. Although gene study is helpful to confirm the syndrome, the clinical findings and light microscopy of hair is distinctive [14].

Conclusion

To the best of our knowledge this is the first ever report of GS3 in two non identical siblings from India. Any patient presenting with silvery hair must undergo light microscopic examination before initiating an exhaustive work up. GS3 should be differentiated from Type 1 and type 2 GS, Chediak Higashi syndrome, and Elejalde Syndrome. GS type 3 needs no active intervention except for regular follow up.

References

- 1. Ellul M, Calvagna V. Griscelli syndrome: a rare neonatal syndrome. Malta Medical journal.July2006;18(2):21-24.
- 2. Menasche G, Ho Chen, Sanal O, Feldmann J, Tezcan I, Ersoy F, et al. Griscelli syndrome restricted to hypopigmentationresults from a melanophilin defect (GS3) or a MYO5A Fexon deletion (GS1). J Clin Invest. 2003;112(3):450–456. [PMID: 12897212]
- 3. Griscelli C, Durandy A, Guy- Grand D, Daguillard F, Herzog C, Prunieras M. A syndrome associating partial albinism and immunodeficiency. Am J Med. 1978; 65;691-702.[PMID: 707528]
- 4. Vieira- Karuta SC et al. Griscelli syndrome and electroencephalography pattern. Arq. Neuro-Psiquiatr.2008;66(2):420-422. [PMID: 18641887]
- 5. Sathish kumar T, Ebenazar S, D moses P. Griscelli syndrome. Indian J dermatol. 2006;51(4):269-71.
- 6. Sheela SR, Latha M, Injody SJ. Griscelli Syndrome: Rab 27a mutation. Indian Pediatr. 2004; 41(9):944-947. [PMID: 15475639]
- 7. Vignesh P, Poovazhagi V, Jeyachandran P. A Rare Case of Griscelli Syndrome. Pediatric Oncall. May 2013; 10(5).
- 8. Manglani M, Adhvaryu K, Seth B.GS a rare case report. Indian Pediatr. 2004; 41:734-737.[PMID: 15297691]
- 9. Kharkar V, Pande S, Mahajan S, Dwiwedi R, Khopkar U .Griscelli syndrome: A new phenotype with circumscribed pigment loss? . Dermatology Online Journal;13(2): 17.[PMID: 17498436]
- 10. Malhotra AK, Bhaskar G, Nanda M, Kabra M, Singh MK, Ramam M. Griscelli syndrome. J Am Acad Dermatol. 2006 Aug;55(2):337-40.[PMID: 16844525]
- 11. Meschede IP, Santos TO, Izidoro-Toledo TC, Gurgel-Gianetti J, Espreafico EM. Griscelli syndrome-type 2 in twin siblings: case report and update on RAB27A human mutations and gene structure. Braz J Med Biol Res. 2008 Oct;41(10):839-48.[PMID: 19030707]
- 12. Reddy RR, Babu BM, Venkateshwaramma B, Hymavathi CH. Silvery Hair Syndrome in Two Cousins: Chediak-Higashi Syndrome vs Griscelli Syndrome, with Rare Associations. Int J Trichology. 2011 Jul-Dec;3(2):107–111. [PMID: 22223973]
- 13. Smith VV, Anderson G, Malone M, Sebire NJ. Light microscopic examination of scalp hair samples as an aid in the diagnosis of paediatric disorders: retrospective review of more than 300 cases from a single centre. J Clin Pathol. 2005;58:1294–1298. [PMID: 16311350]
- 14. Sayyahfar S, Karimi A, Fahimzad A, Ghorubi J, Gharib A, Armin S. First report of Griscelli syndrome from Afghan population in IRAN .Journal of Research in Medical Sciences January & February 2008; 13(1):38-40.

Differentiating features of silvery hair syndromes [1,11,12].

	ES	CHS	GS
Mode of	AR	AR	AR
Wiode of	AK	AK	AK
inheritance			

Hair shaft under	Small &large	Small clumps of	Large clumps of melanin irregularly			
LM	clumps of	melanin	distributed. Clusters of melanin pigment			
	melanin in	regularly	are six times larger than in CHS.			
	irregular pattern	distributed				
LM of blood	No detectable	Giant lysosomes	No detectable alteration			
smear	alteration	inclusion				
		bodies in				
		neutrophilis				
EM of skin	Melanosomes at	Giant	Melanocytes with a massive accumulation			
	different stages of	melanosomes	of mature melanosomes and to some			
	formation in the	within	extent in keratinocytes			
	melanocytes	melanocytes and				
		kerattinocytes				
Histopathology	Irregular sized	Large	Excess pigmentation of melanocytes at			
of skin	melanin granules	melanosomes in	basal layer and scanty pigmentation in			
	dispersed in basal	both melanocytes	skin surrounding the pigmented areas			
	layer	and keratinocytes				
Brain MRI	Cerebellar	Hypersignal;	GS-1	GS-2	GS-3	
	atrophy	encephalitis	Cerebellar	Same as	No	
		secondary to HLH	atrophy	CHS	alteration	
Clinical features	Neuroectodermal-	At early childhood	Primary	Same as	Pigmentary	
	melanolysosomal	Immune	neurological	CGS	alteration	
	disease, silvery	deficiency:	deficiency at		only	
	hair, intense	repetitive	birth			
	tanning,	infections, HLH				
	Neurological &	syndrome				
	ophthalmological					
	abnormalities.					
	Related to or					

	allelic to GS1				
Gene sequencing	MyoVa	LYST	MyoVa	RAB27A	MLPH
		1q42.1-q42.2	15q21),	15q15-q21.1	2q37.3 or
			(myosin-Va	(Rab27a	MyoVa-
			has a	required for	exon F
			determining	exocytosis	
			role in	of cytolytic	
			neuron	granules in	
			function)	cytotoxic T	
				lymphocytes	
				and natural	
				killer cells)	
Treatment	Palliative	Bone marrow	Palliative	Same as	No
	treatment and	transplantation	treatment	CHS	treatment
	support to family		and support		required
			to family		