UC Davis

Dermatology Online Journal

Title

Polypoid amelanotic melanoma: a diagnostic challenge

Permalink

https://escholarship.org/uc/item/2160378m

Journal

Dermatology Online Journal, 24(8)

Authors

Milani-Nejad, Nima Scarbrough, Chase Mauzo, Shakuntala H et al.

Publication Date

2018

DOI

10.5070/D3248041132

Copyright Information

Copyright 2018 by the author(s). This work is made available under the terms of a Creative Commons Attribution-NonCommercial-NoDerivatives License, available at https://creativecommons.org/licenses/by-nc-nd/4.0/

Peer reviewed

Polypoid amelanotic melanoma: a diagnostic challenge

Nima Milani-Nejad¹ MD PhD, Chase Scarbrough¹ DO, Shakuntala H Mauzo², Sara B Peters² MD, Mark A Bechtel¹ MD, David Carr¹ MD

Affiliations: ¹Department of Internal Medicine, Division of Dermatology, The Ohio State University Wexner Medical Center, Columbus Ohio, USA ²Department of Pathology, Division of Dermatopathology, The Ohio State University Wexner Medical Center, Columbus, Ohio

Corresponding Author: David Carr MD, OSU Dermatology, 540 Officenter Place, Suite 240, Columbus, OH, 43230, Tel: 614-293-1707, Email: <u>David.carr@osumc.edu</u>

Abstract

Melanoma is a highly aggressive cutaneous malignancy with considerable risk for metastasis. These malignant tumors are typically pigmented given that they arise from melanocytes capable of producing melanin. Amelanotic melanomas are a rare variant and there is often a delay in diagnosis owing to lack of pigmentation. Although there are various presentations of amelanotic melanoma, a solitary polypoid nodule is unusual and warrants further reporting. Herein, we present a patient with a 3-year history of a tender firm, skin-to-pink colored polypoid nodule. Excisional biopsy and work up showed an aggressive amelanotic melanoma with depth of 20mm and nodal metastasis consistent with stage IIIC disease. This case highlights the necessity of recognition and prompt management of this rare subtype of melanoma.

Keywords: melanoma, amelanotic, metastasis

Introduction

Amelanotic melanoma is a rare subtype of cutaneous melanoma, which can be often be clinically misdiagnosed. Herein, we describe a patient with amelanotic melanoma that presented as an atypical polypoid nodule.

Case Synopsis

A 37-year-old woman with no contributing medical history presented for evaluation of a lesion on the right posterior thigh, which was first noticed

approximately 3 years prior to presentation. It was initially stable in size and asymptomatic but subsequently increased in size and developed tenderness over the course of the 3 months leading up to evaluation in our clinic. Physical examination was significant for a particularly firm 3.6cm×3.1cm skin toned to pink colored polypoid nodule (Figure 1). An urgent excisional biopsy was performed owing lack definitive clinical to diagnosis. Histopathological evaluation was consistent nodular malignant melanoma with a depth of 20mm, Clark's Level V, mitotic count of 10/mm², lymphovascular and perineural invasion, and considerable dermal fibrosis (Figure 2). She was subsequently staged at IIIC melanoma given positive sentinel lymph nodes and negative Magnetic Resonance Imaging of the brain and Positron Emission Tomography studies.

Case Discussion

Herein, we present an unusual and advanced case of malignant melanoma, which posed a diagnostic

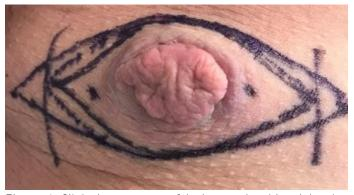

Figure 1. Clinical appearance of the large polypoid nodule prior to excisional biopsy.

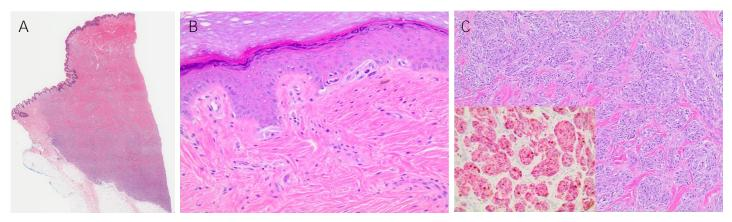

Figure 2. A) Nests of atypical melanocytes extending deep into the dermis with associated dermal fibrosis (H&E, 3×). B) Magnification showing junctional component of atypical melanocytes. H&E, 200×. C) Magnification of the nests of atypical melanocytes. H&E, 100×. Inset: Tumor cells diffusely and strongly positive for Melan-A (cytoplasmic, red chromogen) and shows high proliferative index by Ki-67 (nuclear, 3,3'-Diaminobenzidine chromogen), (Melan-A and Ki-67 double label immunohistochemical stains, 200×).

challenge, highlighting the importance of prompt recognition and intervention of such atypical presentations.

estimated that amelanotic malignant melanomas account for up to 8% of all melanoma cases [1, 2]. Amelanotic melanomas, like their pigmented counterparts, can be subdivided as nodular, superficial spreading, lentiginous, and acral [1]. However, a large polypoid nodule is a very rare presentation, which warrants recognition. In contrast to pigmented melanomas, amelanotic melanomas often present a diagnostic challenge since the traditional ABCDE criteria (asymmetric, irregular borders, color variations, diameter greater than 6mm, and evolution) is insufficient [2, 3]. It is proposed that EFG (elevated, firm, growing) be addended to these criteria to improve detection rates of atypical cases [2]. In our patient, physical examination was notable for an unusually firm nodule, which was likely related to the significant

dermal fibrosis. This observation coupled with the history of rapid and sudden tumor growth were diagnostic clues of a neoplastic process warranting urgent diagnosis and management. Dermoscopy clues such as irregular and dotted vessels have been shown as hallmarks of amelanotic melanoma [4, 5]; however, these can be nonspecific findings.

Conclusion

Amelanotic melanomas are typically diagnosed at a higher tumor stage (based on American Join Committee on Cancer [AJCC]) and Breslow thickness [1, 2] and are associated with poorer survival than their pigmented counterparts [1]. This case highlights an atypical presentation of melanoma and underscores the importance of utilizing clinical clues such as elevation, firmness, and growth for appropriate diagnosis of polypoid amelanotic melanoma.

References

- Thomas NE, Kricker A, Waxweiler WT, et al. Melanoma Study G. Comparison of clinicopathologic features and survival of histopathologically amelanotic and pigmented melanomas: a population-based study. *JAMA Dermatol.* 2014;150(12):1306-314. [PMID: 25162299].
- Gualandri L, Betti R, Crosti C. Clinical features of 36 cases of amelanotic melanomas and considerations about the relationship between histologic subtypes and diagnostic delay. J Eur Acad Dermatol Venereol. 2009;23(3):283-7. [PMID: 19207640].
- 3. Moloney FJ, Menzies SW. Key points in the dermoscopic diagnosis

- of hypomelanotic melanoma and nodular melanoma. *J Dermatol.* 2011;38(1):10-5. [PMID: 21175750].
- Jaimes N, Braun RP, Thomas L, Marghoob AA. Clinical and dermoscopic characteristics of amelanotic melanomas that are not of the nodular subtype. *J Eur Acad Dermatol Venereol*. 2012;26(5):591-6. [PMID: 21585561].
- Papageorgiou V, Apalla Z, Sotiriou E, et al. The limitations of dermoscopy: false-positive and false-negative tumours. *J Eur Acad Dermatol Venereol*. 2018. [PMID: 29314288].