## **UC Davis**

# **Dermatology Online Journal**

#### **Title**

Striated muscle hamartoma presenting as a chin cyst in a newborn

#### **Permalink**

https://escholarship.org/uc/item/00k1192m

### **Journal**

Dermatology Online Journal, 20(7)

#### **Authors**

Shain, Alana Gammon, Bryan Mueller, Claudia et al.

### **Publication Date**

2014

#### DOI

10.5070/D3207023126

## **Copyright Information**

Copyright 2014 by the author(s). This work is made available under the terms of a Creative Commons Attribution-NonCommercial-NoDerivatives License, available at <a href="https://creativecommons.org/licenses/by-nc-nd/4.0/">https://creativecommons.org/licenses/by-nc-nd/4.0/</a>

Peer reviewed

### Volume 20 Number 7 Month 2014

#### Case Presentation

Striated muscle hamartoma presenting as a chin cyst in a newborn

Alana Shain MD<sup>1</sup>, Bryan Gammon MD<sup>1</sup>, Claudia Mueller PhD, MD<sup>2</sup>, Jinah Kim MD, PhD<sup>1,3</sup>

Dermatology Online Journal 20 (7): 12

Stanford Hospital and Clinics, Department of Pathology<sup>1</sup> and Dermatology<sup>3</sup>; Lucile Packard Children's Hospital, Division of Pediatric Surgery<sup>2</sup>

#### **Contact:**

Jinah Kim MD, PhD Stanford Dermatopathology Service Stanford University Medical Center MC5324, L235 Stanford, CA 94305

### **Abstract**

Striated muscle hamartoma is a rare, benign mesenchymal neoplasm that typically arises in the midline of a newborn patient. We report a clinically and histopathologically classic case of striated muscle hamartoma presenting as a chin cyst in a newborn female.

Keywords: Striated muscle hamartoma, rhabdomyomatous mesenchymal hamartoma

### Introduction

Striated muscle hamartoma, or rhabdomyomatous mesenchymal hamartoma, is a benign skin lesion that commonly occurs in the midline of neonates. Striated muscle hamartoma was first described by Hendrick et al. in 1986 in two newborn infants and then renamed "rhabdomyomatous mesenchymal hamartoma" by Mills in 1989 [1,2]. Subsequent case reports of both striated muscle hamartoma and rhabdomyomatous mesenchymal hamartoma have noted associations with congenital anomalies as well as diagnosis in adult and pediatric patients. We report a case of striated muscle hamartoma presenting as a chin cyst, clinically thought to be a sebaceous cyst, in a newborn female.

# Case synopsis

An otherwise healthy female infant, born at term, was noted to have an approximately 1 cm cyst, which appeared to involve the skin and subcutaneous tissue at the tip of her chin without erythema or drainage. An ultrasound demonstrated an oval-shaped, hypo-echogenic nodule in the subcutaneous fat superficial to the mentum, whose tip measured 2 x 1.3 mm. The patient remained asymptomatic but the growth did not regress. Because of its prominent location on the tip of the chin, it was quite disfiguring. It was therefore electively excised when the patient was one year of age.

An excisional biopsy was performed. Intraoperatively, the nodule appeared to involve subcutaneous fat and muscle as well as skin at its tip. Gross evaluation demonstrated a tan, irregular piece of skin measuring 1.1 x 0.8 cm, excised to a depth of 0.5 cm. Cut surfaces were tan, smooth, and focally hemorrhagic.

Histopathologic sections of the chin biopsy demonstrate a hair follicle surrounded by a core of vertically-oriented skeletal muscle fibers. The muscle fibers appear normal and are surrounded by fibroadipose tissue. Unremarkable hair follicles, sebaceous glands,

and eccrine glands are also present. Trichrome and an immunohistochemical stain for desmin highlight the prominent striated muscle fibers. An EVG stain did not show an increase in elastin fibers.

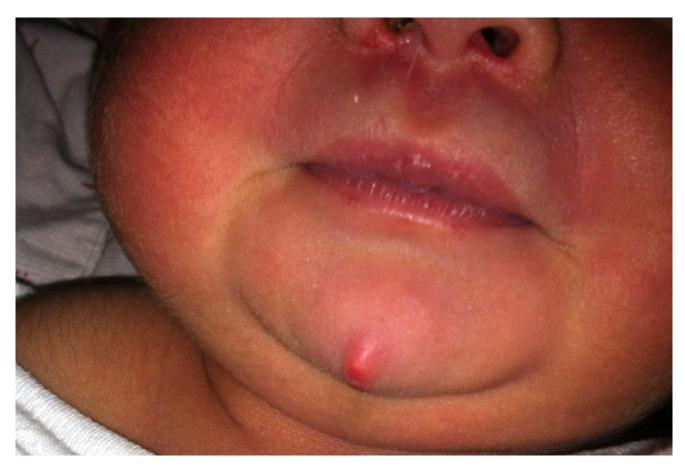

Figure 1. Clinical image demonstrating the cystic-appearing lesion on the patient's chin.

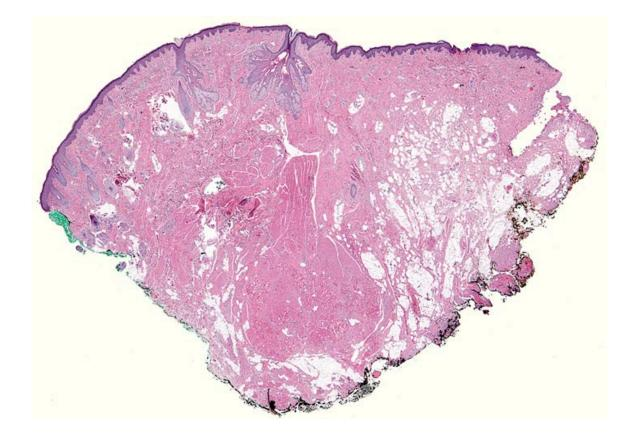

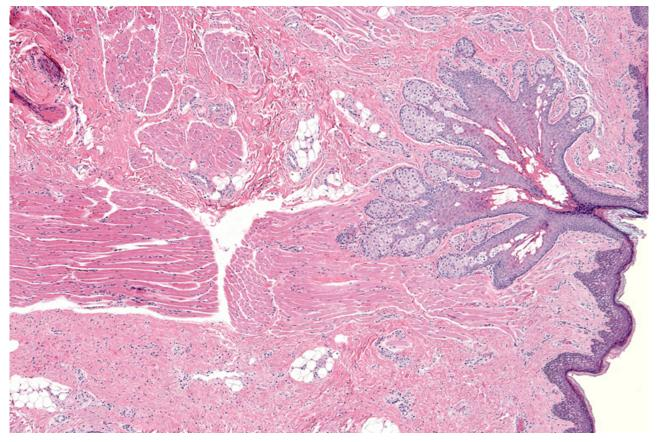

**Figure 2.** Histologic sections (2a: 1X, 2b: 4X) of the chin biopsy demonstrated hamartomatous bland skeletal muscle surrounded by fibroadipose tissue. Unremarkable hair follicles, sebaceous glands, and eccrine glands are also present.

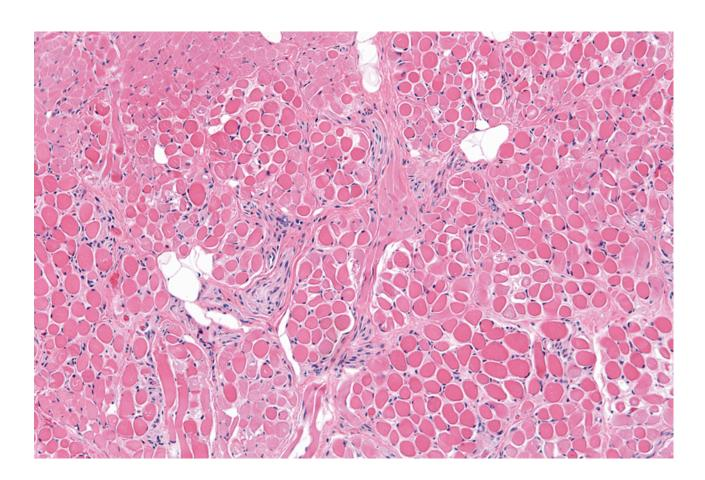

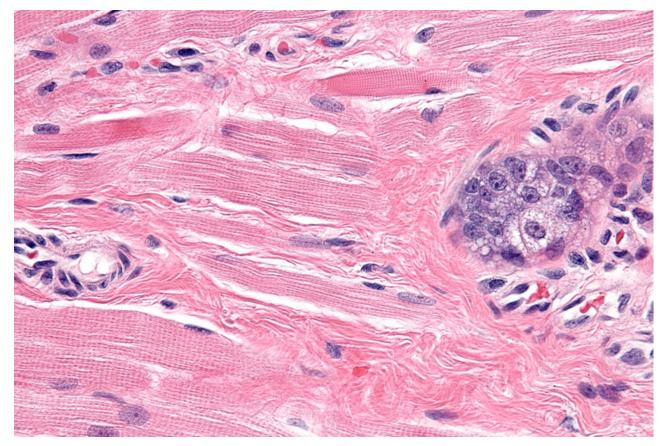

Figure 3. High magnification of striated muscle fibers in cross section (3a: 10X) and adjacent to adnexal structure (3b: 40X)

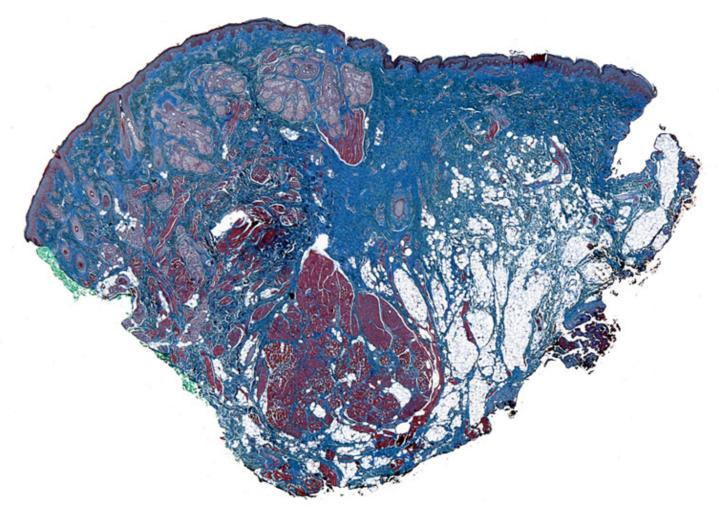

**Figure 4.** A trichrome stain highlights the prominent vertically-oriented skeletal muscle fibers in the dermis.

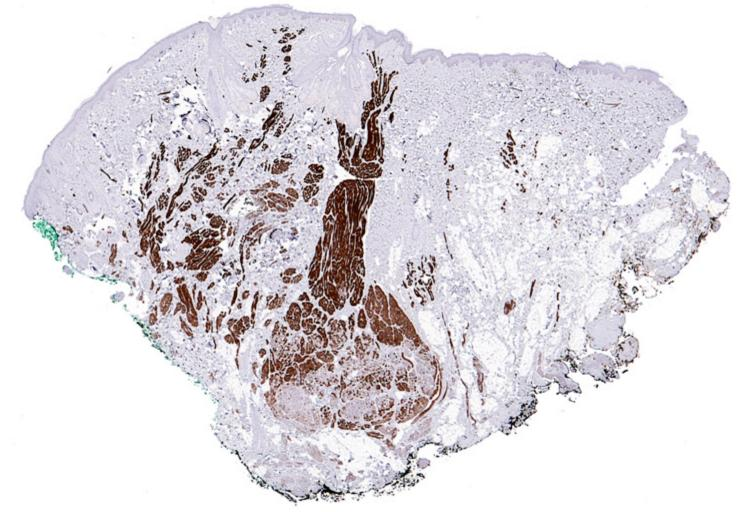

**Figure 5.** Immunohistochemistry for desmin highlights the prominent skeletal muscle fibers in the dermis.

### **Discussion**

The clinical presentation and histopathological findings are consistent with striated muscle hamartoma. These growths occur in both males and females, are typically are present at birth, and occur in the midline [1–10]. Whereas lesions often occur on the head and neck, midline lesions of the vagina and perianal area have also been reported [11,12]. Unusual cases describing presentation as multiple nodules [13–16], in non-midline anatomic positions such as the great toe [17], or in older children and adults have also been described [3,17–20].

This hamartoma typically presents as a nodule or skin tag, but has also been described as a solitary indurated plaque in a 42-year-old female and as depressed plaques resembling scleroderma "en coup de sabre" in a 17-year-old female [19,21]. A number of case reports have noted an association with additional congenital abnormalities and with Delleman syndrome [1,13,22,23]. Striated muscle hamartoma is a benign disorder without reported metastasis.

The diagnosis of striated muscle hamartoma is based on the presence of mature skeletal muscle fibers and other mesenchymal elements (fat, blood vessels, nerves). The dermis typically shows numerous cutaneous adenxae, including hair follicles, sebaceous glands, and sweat glands. Prominent bundles of striated muscle fibers are often seen perpendicular to the epidermis and running alongside sebaceous glands [1,2]. The epidermis is usually unremarkable. However, a case of lentiginous junctional melanocyte proliferation overlying rhabdomyomatous mesenchymal hamartoma has been reported [24]. Rhabdomyoma is an important consideration in the differential diagnosis.

This case highlights a clinically and histopathologically classic example of a rare mesenchymal neoplasm, striated muscle hamartoma, in the midline of a newborn. Histopathologic evaluation is necessary to make this diagnosis because the clinical presentation of the hamartoma can be quite variable. Increased awareness of this unusual entity is necessary to avoid misdiagnosis and overtreatment.

# **References:**

- 1. Hendrick SJ, Sanchez RL, Blackwell SJ, Raimer SS. Striated muscle hamartoma: description of two cases. Pediatr. Dermatol. 1986 Feb;3(2):153–157. PMID: 3952032
- 2. Mills AE. Rhabdomyomatous mesenchymal hamartoma of skin. Am. J. Dermatopathol. 1989 Feb;11(1):58–63. PMID: 2916743
- 3. Sánchez RL, Raimer SS. Clinical and histologic features of striated muscle hamartoma: possible relationship to Delleman's syndrome. J. Cutan. Pathol. 1994 Feb;21(1):40–46. PMID: 8188932
- 4. Elgart GW, Patterson JW. Congenital midline hamartoma: case report with histochemical and immunohistochemical findings. Pediatr. Dermatol. 1990 Sep;7(3):199–201. PMID: 2247388
- 5. Hayes M, van der Westhuizen N. Congenital rhabdomyomatous mesenchymal hamartoma. Am. J. Dermatopathol. 1992 Feb;14(1):64–65. PMID: 1510214
- 6. Farris PE, Manning S, Vuitch F. Rhabdomyomatous mesenchymal hamartoma. Am. J. Dermatopathol. 1994 Feb;16(1):73–75. PMID: 8160932
- 7. Grilli R, Escalonilla P, Soriano ML, Fariña C, Renedo G, Martin L, et al. The so-called striated muscle hamartoma is a hamartoma of cutaneous adnexa and mesenchyme, but not of striated muscle. Acta Derm. Venereol. 1998 Sep;78(5):390. PMID: 9779270
- 8. Ortak T, Orbay H, Unlü E, Uysal C, Uraloğlu M, Sensöz O. Rhabdomyomatous mesenchymal hamartoma. J. Craniofac. Surg. 2005 Nov;16(6):1135–1137. PMID: 16327571
- 9. Solis-Coria A, Vargas-González R, Sotelo-Avila C. Rhabdomyomatous mesenchymal hamartoma presenting as a skin tag in the sternoclavicular area. Pathol. Oncol. Res. Por. 2007;13(4):375–378. PMID: 18158576
- 10. Vaidyanathan M, Williams CECS, Morgan PR. Rhabdomyomatous mesenchymal hamartoma of the tongue. Bmj Case Reports. 2011;2011. PMID: 22692645
- 11. Scrivener Y, Petiau P, Rodier-Bruant C, Cribier B, Heid E, Grosshans E. Perianal striated muscle hamartoma associated with hemangioma. Pediatr. Dermatol. 1998 Aug;15(4):274–276. PMID: 9720690
- 12. Han SH, Song HJ, Hong WK, Lee HS, Choi GS, Shin JH. Rhabdomyomatous mesenchymal hamartoma of the vagina. Pediatr. Dermatol. 2009 Dec;26(6):753–755. PMID: 20199461
- 13. Sahn EE, Garen PD, Pai GS, Levkoff AH, Hagerty RC, Maize JC. Multiple rhabdomyomatous mesenchymal hamartomas of skin. Am. J. Dermatopathol. 1990 Oct;12(5):485–491. PMID: 2244664
- 14. Steele JC, Triantafyllou A, Field EA. Lingual striated muscle hamartoma or herniation? J. Oral Pathol. Med. Off. Publ. Int. Assoc. Oral Pathol. Am. Acad. Oral Pathol. 2004 Sep;33(8):454–455. PMID: 15315481
- 15. De la Sotta P, Salomone C, González S. Rhabdomyomatous (mesenchymal) hamartoma of the tongue: report of a case. J. Oral Pathol. Med. Off. Publ. Int. Assoc. Oral Pathol. Am. Acad. Oral Pathol. 2007 Jan;36(1):58–59. PMID: 17181744
- 16. Williams NP, Shue ACL. Rhabdomyomatous mesenchymal hamartoma: clinical overview and report of a case with spontaneous regression. West Indian Med. J. 2009 Dec;58(6):607–609. PMID: 20583694
- 17. Brinster NK, Farmer ER. Rhabdomyomatous mesenchymal hamartoma presenting on a digit. J. Cutan. Pathol. 2009 Jan;36(1):61–63. PMID: 19125735
- 18. Harris MA, Dutton JJ, Proia AD. Striated muscle hamartoma of the eyelid in an adult woman. Ophthal. Plast. Reconstr. Surg. 2008 Dec;24(6):492–494. PMID: 19033854
- 19. Ball EAM, McGrath EJ, Chong H, Moss ALH. Rhabdomyomatous mesenchymal hamartoma resembling scleroderma "en coup de sabre": a case report and literature review. Br. J. Dermatol. 2010 Jan;162(1):222–224. PMID: 19863507
- 20. Bohn OL, Sanchez-Sosa S. Rhabdomyomatous mesenchymal hamartoma mimicking basal cell carcinoma. Am. J. Dermatopathol. 2009 May;31(3):309–310. PMID: 19384077
- 21. Kim HS, Kim YJ, Kim JW, Yu DS. Rhabdomyomatous mesenchymal hamartoma. J. Eur. Acad. Dermatol. Venereol. Jeadv. 2007 Apr;21(4):564–565. PMID: 17374004
- 22. Read RW, Burnstine M, Rowland JM, Zamir E, Rao NA. Rhabdomyomatous mesenchymal hamartoma of the eyelid: report of a case and literature review. Ophthalmology. 2001 Apr;108(4):798–804. PMID: 11297501
- 23. Takeyama J, Hayashi T, Sanada T, Shimanuki Y, Saito M, Shirane R. Rhabdomyomatous mesenchymal hamartoma associated with nasofrontal meningocele and dermoid cyst. J. Cutan. Pathol. 2005 Apr;32(4):310–313. PMID: 15769282
- 24. Biswas A, Gey van Pittius D. Rhabdomyomatous mesenchymal hamartoma with lentiginous melanocytic hyperplasia: an inductive phenomenon or component of the hamartoma? Am. J. Dermatopathol. 2008 Oct;30(5):488–491. PMID: 18806496